

Imaging modalities to assess oxygen status in glioblastoma

Aurélien Corroyer-Dulmont, Ararat Chakhoyan, Solène Collet, Lucile Durand, Eric T. Mackenzie, Edwige Petit, Myriam Bernaudin, Omar Touzani, Samuel Valable

▶ To cite this version:

Aurélien Corroyer-Dulmont, Ararat Chakhoyan, Solène Collet, Lucile Durand, Eric T. Mackenzie, et al.. Imaging modalities to assess oxygen status in glioblastoma. Frontiers in Medicine, 2015, 2, pp.57. 10.3389/fmed.2015.00057 . hal-02292354

HAL Id: hal-02292354 https://normandie-univ.hal.science/hal-02292354v1

Submitted on 29 Oct 2019

HAL is a multi-disciplinary open access archive for the deposit and dissemination of scientific research documents, whether they are published or not. The documents may come from teaching and research institutions in France or abroad, or from public or private research centers. L'archive ouverte pluridisciplinaire **HAL**, est destinée au dépôt et à la diffusion de documents scientifiques de niveau recherche, publiés ou non, émanant des établissements d'enseignement et de recherche français ou étrangers, des laboratoires publics ou privés.



Imaging modalities to assess oxygen status in glioblastoma

Aurélien Corroyer-Dulmont^{1,2,3,4}*, Ararat Chakhoyan^{1,2,3,4}, Solène Collet^{1,2,3,4}, Lucile Durand^{1,2,3,4}, Eric T. MacKenzie^{1,2,3,4}, Edwige Petit^{1,2,3,4}, Myriam Bernaudin^{1,2,3,4}, Omar Touzani^{1,2,3,4} and Samuel Valable^{1,2,3,4}*

¹ CNRS, UMR 6301-Imagerie et stratégies thérapeutiques des pathologies cérébrales et tumorales (ISTCT), CERVOxy group, GIP Cyceron, Caen, France, ² CEA, Direction des Sciences du Vivant (DSV)/Institut d'Imagerie Biomédicale (I2BM), UMR 6301-Imagerie et stratégies thérapeutiques des pathologies cérébrales et tumorales (ISTCT), CERVOxy group, GIP Cyceron, Caen, France, ³ Université de Caen Normandie, UMR 6301-Imagerie et stratégies thérapeutiques des pathologies cérébrales et tumorales (ISTCT), CERVOxy group, GIP Cyceron, Caen, France, ⁴ Esplanade de la Paix, Normandie Université, Caen, France

OPEN ACCESS

Edited by:

Michel Chérel, University of Nantes, France

Reviewed by:

Serge Goldman, Université Libre de Bruxelles Hôpital Érasme, Belgium Amandine Pallardy, Centre Hospitalier Universitaire de Nantes, France

*Correspondence:

Aurélien Corroyer-Dulmont and Samuel Valable, UMR 6301-ISTCT, GIP Cyceron, Bd H Becquerel, BP 5229, Caen Cedex 14074, France aurelien.dulmont@gmail.com; valable@cyceron.fr

Specialty section:

This article was submitted to Nuclear Medicine, a section of the journal Frontiers in Medicine

> Received: 11 June 2015 Accepted: 03 August 2015 Published: 19 August 2015

Citation:

Corroyer-Dulmont A, Chakhoyan A, Collet S, Durand L, MacKenzie ET, Petit E, Bernaudin M, Touzani O and Valable S (2015) Imaging modalities to assess oxygen status in glioblastoma. Front. Med. 2:57. doi: 10.3389/fmed.2015.00057 Hypoxia, the result of an inadequacy between a disorganized and functionally impaired vasculature and the metabolic demand of tumor cells, is a feature of glioblastoma. Hypoxia promotes the aggressiveness of these tumors and, equally, negatively correlates with a decrease in outcome. Tools to characterize oxygen status are essential for the therapeutic management of patients with glioblastoma (i) to refine prognosis, (ii) to adapt the treatment regimen, and (iii) to assess the therapeutic efficacy. While methods that are focal and invasive in nature are of limited use, non-invasive imaging technologies have been developed. Each of these technologies is characterized by its singular advantages and limitations in terms of oxygenation status in glioblastoma. The aim of this short review is, first, to focus on the interest to characterize hypoxia for a better therapeutic management of oxygenation/hypoxia and their direct implication for patient care.

Keywords: hypoxia, glioblastoma, MRI, PET, multimodal imaging

Hypoxia and Glioblastoma

As an aggressive solid tumor, glioblastoma (GBM) presents cardinal histological features of chaotic microvascular proliferation and necrotic foci. However, the neoangiogenesis is dysfunctional and normal tissue oxygen tension is not maintained (1). The resulting imbalance between oxygen consumption and supply is called hypoxia. An important spatial heterogeneity is observed in GBM with severely hypoxic zones and peripheral infiltration accompanied by a microvascular proliferation (2). GBM cells, in hypoxic conditions, express transcriptional factors, such as the hypoxia-inducible factor (HIF), which, by the induction of various gene expressions, is involved in tumor cell adaptation. Hypoxia plays a pivotal role in the spread of tumor cells and, hence, invasion (3). Hypoxia is also a key factor in the rapaciousness of human GBM and the characterization of hypoxia discriminates poor from long outcomes (4). Moreover, hypoxia greatly impacts therapeutic efficacy. For instance, it is known that the degree of oxygenation is critical for the efficacy of both radiation therapy and chemotherapy (5). All these aspects are summarized in **Figure 1**.

Abbreviations: BLI, bioluminescence imaging; EPR, electron paramagnetic resonance; GBM, glioblastoma; HB, hemoglobin; HIF, hypoxia-inducible factor; MRI, magnetic resonance imaging; NIRS, near infrared spectroscopy; PET, positron emission tomography; p_tO_2 , tissular oxygen pressure; SO₂, oxygen saturation.

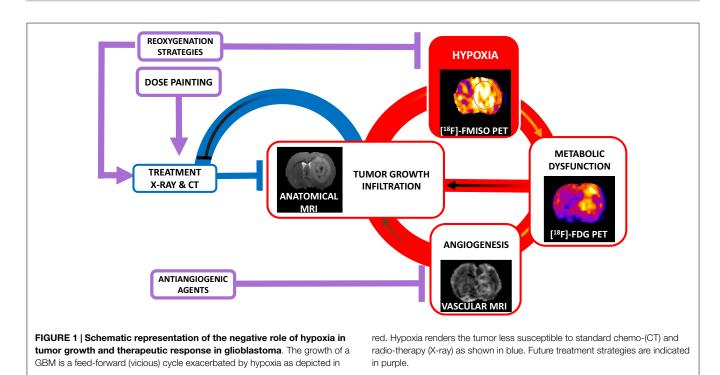

Hence, the assessment of tissue oxygen tension in GBM is crucial to personalize the treatment for each patient and to monitor its efficacy. Various methods, more or less invasive (**Table 1**), have been developed to assess the level of oxygenation at different compartments ranging from blood to cells.

Identification of Hypoxia at the Molecular Scale: Immunohistochemistry

Evaluation of hypoxia at the molecular scale can be performed by the detection of hypoxia-activated endogenous molecules, such as HIF α , and its targets, such as CAIX, Glut1, and VEGF. Another approach is to detect pimonidazole uptake in cells after systemic administration prior to biopsy. Immunohistochemistry has demonstrated its usefulness in the classification of GBM patients as a function of the level of hypoxia within the tumor and then predict recurrence and overall survival (4). The limitation to this technique is its invasive nature and the approach is restricted to a small biopsy, which may be not representative of the entire tumoral mass. Ideally and given the temporo-spatial heterogeneity of GBM, a method able to continuously and repeatedly assess hypoxia by three-dimensional imaging would be more than desirable.

Assessment of Local Tissue Oxygenation: Intracerebral Probes

The most direct assessment of tissue oxygenation is to measure the regional tissular oxygen pressure (p_tO_2) by probes implanted directly into the brain. The first probe developed was the Eppendorf polarographic p_tO_2 electrode, which relies on the measurement of the current generated at a cathode coated with thin gold by ionization of oxygen at −700 mV. The needle is mounted on a stepping motor that sequentially advances and retracts the needle tip. This approach allows the creation of a histogram of p_tO_2 recorded from the tissue of interest. The temporal assessment of p_tO_2 is possible but the electrochemical reduction reduces the dissolved oxygen causing a continuous signal decrease with time. A second probe, more recently used, is the OxyLiteTM probe (Oxford-Optronix). Light pulses carried by an optical fiber induce pulsatile fluorescence of a ruthenium luminophore incorporated into a silicone rubber polymer at the probe tip. The lifetime of the fluorescent pulses is inversely proportional to the oxygen tension in the tip. In a syngeneic model of rhabdomyosarcoma, the sensitivity of this method was exemplified by a real-time variation of tumor p_tO_2 during induced hypercapnia (6).

Despite the fact that oxygen sensitive probes allow a direct assessment of p_tO_2 , their major limitation is that they only allow a focal measurement of O_2 tensions. It is not possible to ascertain the exact location of the probe, e.g., in a necrotic or a peripheral area of the tumor. A second disadvantage is the invasiveness of these probes, which are unlikely to have clinical applications. Finally, there is also the fact that histography consumes oxygen.

Assessment of Hypoxia in Glioblastoma with Imaging

Several imaging methods have been developed to assess oxygen status in GBM patients but two main approaches are widely employed and based on MRI and PET technologies. These methods evaluate the level of oxygen in different physiological compartments: blood vessels (oxygen saturation, SO₂), tissue (p_tO_2), or cellular level and can thus render directly or indirectly indices of oxygenation.

TABLE 1 | Methodological approaches to evaluate oxygenation in glioblastoma: advantages and limitations.

	Advantages	Limitations
Immunohistochemistry	Routinely performed in neuropathology labs	Indirect assessment of p_tO_2 Invasive and localized
Probes	Direct and quantitative assessment of p_tO_2	Invasive and localized Low reproducibility Consumption of oxygen (for Eppendorf probes)
NIRS	Setup and application in clinical routine are easy No contrast agent injection	Indirect assessment of p_tO_2 Superficial and regional
qBOLD	Setup and application in clinical routine are easy Whole brain characterization Sensitive	Indirect assessment of $\ensuremath{p_tO_2}$ Specificity for hypoxia needs to be validated
[¹⁹ F]-MRI	Direct and quantitative assessment of $\ensuremath{p_tO_2}$	Needs contrast agent injection potentially toxic Needs ¹⁹ F coil (not easy for clinic application) Relatively low spatial resolution
EPR imaging	Direct and quantitative assessment of p_tO_2 Whole brain characterization	Localized (for EPR) Very low spatial resolution No studies in brain tumors
MOBILE	Whole brain characterization	Indirect and relative assessment of $p_t O_2$ No studies in brain tumors
Bioluminescence imaging	Indicator of cellular hypoxia	Needs genetically engineered tumor cells Not applicable for patients
¹⁵ Oxygen	Whole brain characterization	Administration of a gaseous radioactive contrast agent No linear relation between oxygen consumption and cellular hypoxia
[⁶² Cu]/[⁶⁴ Cu]-ATSM	Characterization of moderate hypoxia Whole brain characterization	Injection of a radioactive contrast agent Long half-life (12.7 h) Specificity for hypoxia is discussed
[¹⁸ F]-FMISO	Indicator of cellular hypoxia Particularly adapted to radiation therapy modulation Whole brain characterization	Injection of a radioactive contrast agent Relative long time before steady-state acquisition (2 h)
[¹⁸ F]-FAZA	Indicator of cellular hypoxia More rapid clearance than [¹⁸ F]-FMISO Whole brain characterization	Injection of a radioactive contrast agent Needs to be validated in a greater number of studies
[¹⁸ F]-HX4 and [¹⁸ F]-FETNIM	Indicator of cellular hypoxia Whole brain characterization	Injection of a radioactive contrast agent Not recommended for brain tumors
[¹⁸ F]-EF5	Indicator of cellular hypoxia Sensitivity near to immunohistochemistry Whole brain characterization	Injection of a radioactive contrast agent Synthesis of radiotracer remains difficult
[¹⁸ F]-RP-170	Reflect of cellular hypoxia Whole brain characterization	Injection of a radioactive contrast agent Needs to be validated in a greater number of studies

Estimation of Tumor Hypoxia in the Vascular Compartment: NIRS and BOLD-MRI

Near Infrared Spectroscopy

Near infrared spectroscopy (NIRS) is a simple, non-invasive but indirect method to characterize the level of oxygenation in blood. Hemoglobin (Hb) has an important photon absorption level in the near infrared range. The absorption spectrum is different if the hemoglobin is fully oxygenated or fully deoxygenated (deoxyHb). NIRS is able to characterize the concentration of the different forms of hemoglobin to reflect oxygen saturation (7). However, the NIRS characterization is superficial and is only reliable to a depth of 3–5 mm in the adult.

Blood Oxygen Level-Dependent MRI

Blood oxygen level-dependent MRI (BOLD-MRI) is a tomographic approach to detect changes in paramagnetic deoxyHb. From the complex relationship between T2* and the Hb/deoxyHb ratio, a method to measure the SO₂ has been developed and termed as qBOLD-MRI where "q" stands for quantitative. The relationship between the T2* signal and SO₂ is multifactorial and depends on several parameters, such as cerebral blood volume (CBV), local hematocrit, T2 value, B₀ field, and oxygen saturation (8). With the quantification and integration of these parameters, a SO₂ map can be obtained. At a preclinical level, Christen and colleagues (8) have demonstrated the sensitivity of this method to detect changes not only in brain oxygenation during hypoxemia episodes but also in murine orthotopic models of GBM (9). Given that anatomical MRI is in use routinely, additional scan time to characterize tumor hypoxia by qBOLD-MRI could yield meaningful clinical data. The ready accessibility of MRI tempts one to use BOLD-MRI to assess hypoxia. However, BOLD-MRI, entirely focused on the vascular compartment (SO₂), corresponds to an indirect assessment of oxygenation in tissue. While the use of qBOLD-MRI corrects some pitfalls in the standard BOLD-MRI technique (10), the specificity of this approach for hypoxia still

requires validation. Indeed, SO₂ and p_tO_2 are non-linear and various parameters affect the sigmoid shape of the relationship between the two parameters. Nonetheless, the extrapolation of p_tO_2 from SO₂ is feasible under physiological circumstances, it is highly critical in a tumoral environment with several disturbed metabolic processes.

Imaging of Oxygenation in the Tissue Compartment: ¹⁹F-MRI and EPRI

[¹⁹F]-MRI

The relaxivity (R1) of contrast agents saturated with 19 fluorine (such as perfluorocarbons or hexafluorobenzene administered either intravenously or directly in the brain tissue) is directly proportional to p_tO_2 . In a murine GBM model, Lemaire and colleagues (11) have shown the ability of $[^{19}\mathrm{F}]$ -MRI to characterize the difference of tumor oxygenation between basal conditions ($p_tO_2\approx 10\,\mathrm{mmHg}$) and during inhalation of 100% oxygen ($p_tO_2\approx 170\,\mathrm{mmHg}$). Although $[^{19}\mathrm{F}]$ -MRI is quantitative, this approach is limited by the potential toxicity of the tracer.

Electron Paramagnetic Resonance Imaging

Electron paramagnetic resonance (EPR) specifically responds only to atoms or molecules with unpaired electrons, including free radicals, free electrons, and some valence states of metal ions. The phenomenon that is observed with EPR is the transition (resonance absorption of energy) between the two energy states that can occur in an unpaired electron system placed within a magnetic field. This field separates the energy states associated with the two possible spin states of unpaired electrons. The presence of other unpaired electron species can affect the EPR spectrum. Molecular oxygen, with two unpaired electrons, can be detected either directly by EPR at ambient conditions due to fast relaxation of spins or detected indirectly from the oxygen-induced changes in the EPR spectrum of other paramagnetic probes in the system. From oxygen-induced EPR line bandwidth, one can quantify the oxygen concentration (12), in a preclinical study, have shown the ability and repeatability of electron paramagnetic resonance imaging (EPRI) to evaluate the different levels of oxygen in four brain tumor models. Furthermore, EPRI permits a spatial localization of p_tO_2 (13). However, because the signal is weak in EPRI, the slice thickness is important and the spatial resolution relatively low.

Assessment of Oxygenation at the Cellular Level: MOBILE and BLI

Mapping of Oxygen by Imaging Lipid relaxation Enhancement-MRI

Because oxygen is 11 times more soluble in lipids than in water, it has been proposed to measure T1 relaxivity in lipids for the assessment of oxygen status (14). With GBM, this method holds promise given that the cerebral concentration of phospholipids is important in the brain. However, even if this method is sensitive to changes in p_tO_2 during gas inhalation, for example, studies in brain tumors have yet to be performed.

Bioluminescence Imaging

Bioluminescence imaging (BLI) is based on the detection of light emitted by cells expressing a luciferase gene under the control of a hypoxia-sensitive promoter containing hypoxia response elements (HRE) sequences, has been advanced to measure brain hypoxia. An engineered human GBM cell line expressing luciferase under the control of HRE was implanted orthotopically and well correlated with other hypoxic reporters (15). Nonetheless, BLI has a low-spatial resolution and the tumoral heterogeneity will be difficult to assess and no translation to man is feasible.

Assessment of Hypoxia with PET

¹⁵Oxygen

The first PET radiotracer, used to assess oxygen levels in brain, was the positron emitter ¹⁵Oxygen which allowed several validated quantitative methods to map cerebral blood flow (CBF), CBV, oxygen extraction fraction (OEF), and the cerebral metabolic rate of oxygen (CMRO₂) using ¹⁵O-labeled H₂O, CO, and O₂ (16). These methods are considered as the "gold standard" and are widely employed, among others, in the study of stroke.

However, these methods are not immediately translatable to oncology. Tumor metabolism is driven by the rate of glycolysis but without a corresponding increase in aerobic metabolism (the Warburg effect). In neoplasm, the inability of these techniques to reflect neither p_tO_2 nor true CMRO₂ has led to the development of various other PET tracers better adapted to this end. Two classes of radiotracers are employed: the 62/64Cu labeled-diacetyl-bis(N4-methylthiosemicarbazone) and ¹⁸F-labeled nitroimidazoles analogs, discussed as follows.

Cu-Diacetyl-bis(N4-Methylthiosemicarbazone) ([⁶⁴Cu] or [⁶²Cu]-ATSM)

[⁶²/⁶⁴Cu]-ATSM has been promoted, not as an oxygen sensor, but as a hypoxia biomarker. Cu(II)-ATSM is reduced to an unstable Cu(I)-ATSM and then re-oxidized if oxygen is present but otherwise becomes trapped in hypoxic cells. This radiotracer has the capability to characterize moderate hypoxia with an enhanced uptake observed when p_tO_2 is <35 mmHg (17). The long half-life of [64CU]-ATSM (12.7 h) is an advantage because production and transport would not only permit utilization in different clinical research centers but also a limitation in terms of radioprotection and the impossibility to repeat the measure more than once a week. With respect to neurooncology, Tateishi and colleagues (18) examined the interest of using [62Cu]-ATSM for glioma grading and correlated $[^{62}Cu]$ -ATSM uptake with HIF-1 α expression in glioma patients. However, several studies have suspected a nonspecificity of this radiotracer in hypoxia with an absence of correlation between the spatial distribution of [64Cu]-ATSM uptake immunohistochemical characterization of hypoxia (19).

Fluorinated Nitroimidazole Compounds

Nitroimidazoles enter viable cells by passive diffusion where they undergo an active reduction. Under normoxic conditions, these molecules are re-oxidized and diffuse out of the cell. By contrast, in severe hypoxia, they eventually become irreversibly trapped in the cell at a threshold $p_tO_2 <\!\!10\,mmHg$. Several nitroimidazole radiotracers are at various stages of preclinical and clinical development.

[¹⁸F]-Fluoromisonidazole ([¹⁸F]-FMISO)

Highly selective for hypoxia, $[^{18}F]$ -FMISO is the lead candidate to assess hypoxia with PET and is the most extensively studied radiotracer in clinical investigations. In high-grade glioma, where the p_tO_2 in the tumor is remarkably low (around 7 mmHg), $[^{18}F]$ -FMISO is increasingly used to estimate hypoxia (20). In our group, we have shown the ability of $[^{18}F]$ -FMISO to discriminate various states of hypoxia in different GBM models (21, 22). Others studies have shown that the uptake of $[^{18}F]$ -FMISO is inversely correlated to overall survival in GBM patients (23). The major limitation of this approach is the low sensitivity to moderate hypoxia (between 10 and 30 mmHg). The second limitation of this radiotracer is its relative long washout in non-hypoxic cells to obtain an optimal contrast (between 2 and 4 h after tracer injection).

Other Hydrophilic Tracers

[¹⁸F]-Fluoroazomycin-Arabinoside ([¹⁸F]-FAZA), [¹⁸F]-Flortanidazole ([¹⁸F]-HX4) and [¹⁸F]-Fluoroerythronitroimidazole ([¹⁸F]-FETNIM), 1-[2-[¹⁸F] Fluoro-1-(Hydroxymethyl)-Ethoxy]Methyl-2-Nitroimidazole ([¹⁸F]-RP-170)

These tracers ([¹⁸F]-Fluoroazomycin-arabinoside ([¹⁸F]-FAZA), [¹⁸F]-Flortanidazole ([¹⁸F]-HX4), and [¹⁸F]-fluoroerythronitro imidazole ([¹⁸F]-FETNIM), 1-[2-[¹⁸F] Fluoro-1-(hydroxyme thyl)-ethoxy]methyl-2-nitroimidazole ([¹⁸F]-RP-170) because of their hydrophilic character, have a more rapid plasma half-life and rapid clearance from tissues than [¹⁸F]-FMISO. [¹⁸F]-FAZA has been used to determine hypoxia in models of gliomas and discriminated clusters of hypoxia and necrosis (24). [¹⁸F]-FAZA awaits clinical investigation for GBM patients. In glioma patients, [¹⁸F]-RP-170 was compared to p_tO_2 and HIF-1 α immunostaining and a selectivity of this tracer for hypoxia was observed (25). However, regarding their highly hydrophilic properties, these radiotracers are not recommended the study of brain tumors because their uptake will be largely influenced by BBB disruption (26).

2-(2-Nitro-1H-imidazol-1-yl)-N-(2,2,3,3,3-pentafluoropropyl)-acetamide ([¹⁸F]-EF5)

In contradistinction to the hydrophilic tracers, a lipophilic radiotracer, [¹⁸F]-EF5, has been studied to detect hypoxia in human GBM. Initially, it was used for immunohistochemistry, [¹⁸F]-EF5 possesses a sensitivity near to that of immunohistochemistry but the synthesis seems problematic (27).

Interest of PET Tracers in the Management of GBM Patients

The conventional treatment of GBM is surgical resection when possible, followed by radiotherapy along with concomitant chemotherapy. Despite these treatment protocols, the median

Optimization of Conventional Treatments

In the therapeutic management of glioma patients, it has been proposed to use imaging biomarkers of hypoxia to adapt the treatment according to hypoxic status (20). [¹⁸F]-FMISO seems particularly suited for the modulation of radiation dose in GBM because the range of p_tO_2 identified by [¹⁸F]-FMISO (from 0 to 10 mmHg) corresponds to the scale used to define the radiation dose adapted for hypoxic, radioresistant tumors (28). Hence, authors have advanced the use of the spatial information derived from [¹⁸F]-FMISO to compute the prescription for the radiation dose (29). The aim of dose escalation is (i) to increase the efficacy of treatment in hypoxic area, (ii) to compensate for the spatial heterogeneity, and (iii) to reduce the toxicity to healthy tissue. While a boost of radiotherapy in the most hypoxic areas appears attractive, this concept still requires validation.

Treatment Orientation

Glioblastoma is densely vascularized tumors and, therefore, targeted anti-angiogenic therapies, such as bevacizumab, (a humanized monoclonal antibody raised against VEGF), has been suggested, although recent phase III trials demonstrated disappointing results. An explanation for the failure could be that no patient selection was performed prior to the initiation of the treatment. PET-based imaging of hypoxia could be performed before treatment to stratify eligible patients for the antiangiogenic strategy. After selection by markers of hypoxia, the use of radiosensitizers has also been proposed for head and neck cancers (EORCT trail 1219), an approach that could be applied to GBM patients. Our group has also demonstrated that hypoxiainducible genes, such as erythropoietin, are involved in GBM growth and resistance to treatment (5). Grounded on hypoxia imaging, such proteins would represent novel and original targets for therapy.

Assessment of Treatment Effects

The interest in anti-VEGF therapies has been rekindled since the emergence of the concept of "normalization." Anti-angiogenic treatments are now planned to transiently improve tumor vasculature, resulting in increased tumor perfusion and oxygenation. In a preclinical study in GBM, we have shown that sunitinib treatment decreases [¹⁸F]-FMISO uptake hypothetically due to vascular normalization (21). Similarly, Titz and colleagues (30) have proposed to program a model of responsivity to anti-angiogenic treatments from PET imaging of hypoxia in patients.

Conclusion

It is widely accepted that hypoxia is important not only in tumor growth but also in response to various therapeutic regimens. The characterization of oxygenation by non-invasive imaging remains a challenge for the management and adaptation of conventional treatments (radio- and chemotherapy) as well as to follow the efficacy of treatment. Several attempts have been made to develop methods to measure and image tumor oxygen tensions *in vivo* without consuming oxygen and thus without exacerbating the degree of hypoxia. Various approaches have been proposed to evaluate brain oxygenation at different scales from vascular to molecular levels. In this review, we argue that, despite development of several other methods (summarized **Table 1**), PET imaging (especially with fluorinated nitroimidazole compounds) seems to be, until now, the most relevant tool to characterize hypoxia in GBM.

Author Contributions

Manuscript drafting or manuscript revision for important intellectual content: all authors. Manuscript final version approval:

References

- Beppu T, Kamada K, Yoshida Y, Arai H, Ogasawara K, Ogawa A. Change of oxygen pressure in glioblastoma tissue under various conditions. *J Neurooncol* (2002) 58:47–52. doi:10.1023/A:1015832726054
- Inda M-D-M, Bonavia R, Seoane J. Glioblastoma multiforme: a look inside its heterogeneous nature. *Cancers (Basel)* (2014) 6:226–39. doi:10.3390/ cancers6010226
- Vaupel P. Hypoxia and aggressive tumor phenotype: implications for therapy and prognosis. Oncologist (2008) 13(Suppl 3):21–6. doi:10.1634/theoncologist. 13-S3-21
- Evans S, Jenkins K, Chen H. The relationship among hypoxia, proliferation, and outcome in patients with de novo glioblastoma: a pilot study. *Transl Oncol* (2010) 3:160–9. doi:10.1593/tlo.09265
- Pérès EA, Gérault AN, Valable S, Roussel S. Silencing erythropoietin receptor on glioma cells reinforces efficacy of temozolomide and X-rays through senescence and mitotic catastrophe. *Oncotarget* (2015) 6:2101–19.
- Tran L-B-A, Bol A, Labar D, Jordan B, Magat J, Mignion L, et al. Hypoxia imaging with the nitroimidazole 18F-FAZA PET tracer: a comparison with OxyLite, EPR oximetry and 19F-MRI relaxometry. *Radiother Oncol* (2012) 105:29–35. doi:10.1016/j.radonc.2012.04.011
- Mehagnoul-Schipper DJ, van der Kallen BFW, Colier WNJM, van der Sluijs MC, van Erning LJTO, Thijssen HOM, et al. Simultaneous measurements of cerebral oxygenation changes during brain activation by near-infrared spectroscopy and functional magnetic resonance imaging in healthy young and elderly subjects. *Hum Brain Mapp* (2002) 16:14–23. doi:10.1002/hbm.10026
- Christen T, Lemasson B, Pannetier N, Farion R, Segebarth C, Rémy C, et al. Evaluation of a quantitative blood oxygenation level-dependent (qBOLD) approach to map local blood oxygen saturation. *NMR Biomed* (2011) 24:393–403. doi:10.1002/nbm.1603
- Lemasson B, Christen T, Serduc R, Maisin C, Bouchet A, Le Duc G, et al. Evaluation of the relationship between MR estimates of blood oxygen saturation and hypoxia: effect of an antiangiogenic treatment on a gliosarcoma model. *Radiology* (2012) 265:743–52. doi:10.1148/radiol.12112621
- Baudelet C, Gallez B. Current issues in the utility of blood oxygen level dependent BOLD MRI for the assessment of modulation in tumor oxygenation. *Curr. Med. Imaging Rev.* (2005) 1:229–43. doi:10.2174/157340505774574754
- Lemaire L, Bastiat G, Franconi F, Lautram N, Duong Thi Dan T, et al. (2013). Perfluorocarbon-loaded lipid nanocapsules as oxygen sensors for tumor tissue pO₂ assessment. *Eur J Pharm Biopharm* 84:479–86. doi:10.1016/j.ejpb. 2013.01.003
- 12. Khan N, Mupparaju S, Hou H, Williams BB, Swartz H. Repeated assessment of orthotopic glioma pO(2) by multi-site EPR oximetry: a technique with the potential to guide therapeutic optimization by repeated measurements of oxygen. *J Neurosci Methods* (2012) **204**:111–7. doi:10.1016/j.jneumeth.2011. 10.026
- 13. Matsumoto S, Saito K, Yasui H, Morris HD, Munasinghe JP, Lizak M, et al. EPR oxygen imaging and hyperpolarized 13C MRI of pyruvate metabolism as noninvasive biomarkers of tumor treatment response to a glycolysis inhibitor

all authors. Literature research: AC-D, AC, SC, EM, OT, and SV. Manuscript editing: AC-D, EM, and SV. Figure preparation: AC-D, AC, EM, and SV.

Acknowledgments

This study was funded by the Institut National Contre le Cancer (INCa), the Centre National de la Recherche Scientifique (CNRS), the French Ministère de l'Enseignement Supérieur et de la Recherche (MESR), the University of Caen- Normandie (UNI-CAEN), the Conseil Régional de Basse-Normandie, the European Union-Fonds Européen de Développement Régional (FEDER) "L'Europe s'engage en Basse-Normandie," the French National Agency for Research called "Investissements d'Avenir" no. ANR-11-LABEX-0018-01, ANR-11-BSV5-0004.

3-bromopyruvate. Magn Reson Med (2013) **69**:1443-50. doi:10.1002/mrm. 24355

- Jordan BF, Magat J, Colliez F, Ozel E, Fruytier AC, Marchand V, et al. Mapping of oxygen by imaging lipids relaxation enhancement: a potential sensitive endogenous MRI contrast to map variations in tissue oxygenation. *Magn Reson Med* (2013) **70**:732–44. doi:10.1002/mrm.24511
- Lo Dico A, Valtorta S, Martelli C, Belloli S, Gianelli U, Tosi D, et al. Validation of an engineered cell model for in vitro and in vivo HIF-1α evaluation by different imaging modalities. *Mol Imaging Biol* (2014) 16:210–23. doi:10.1007/s11307-013-0669-0
- Moustafa RR, Baron J-C. Clinical review: imaging in ischaemic stroke implications for acute management. *Crit Care* (2007) 11:227. doi:10.1186/cc5973
- Toma-Dasu I, Dasu A, Brahme A. Quantifying tumour hypoxia by PET imaging: a theoretical analysis. *Adv Exp Med Biol* (2009) 645:267–72. doi:10.1007/978-0-387-85998-9
- Tateishi K, Tateishi U, Sato M, Yamanaka S, Kanno H, Murata H, et al. Application of 62Cu-diacetyl-bis (N4-methylthiosemicarbazone) PET imaging to predict highly malignant tumor grades and hypoxia-inducible factor-1α expression in patients with glioma. *AJNR Am J Neuroradiol* (2013) 34:92–9. doi:10.3174/ajnr.A3159
- Carlin S, Zhang H, Reese M, Ramos NN, Chen Q, Ricketts S-A. A comparison of the imaging characteristics and microregional distribution of 4 hypoxia PET tracers. J Nucl Med (2014) 55:515–21. doi:10.2967/jnumed.113.126615
- Cher LM, Murone C, Lawrentschuk N, Ramdave S, Papenfuss A, Hannah A, et al. Correlation of hypoxic cell fraction and angiogenesis with glucose metabolic rate in PET, and immunohistochemical studies. *J Nucl Med* (2006) 47:410–8.
- 21. Valable S, Petit E, Roussel S, Marteau L, Toutain J, Divoux D, et al. Complementary information from magnetic resonance imaging and (18)Ffluoromisonidazole positron emission tomography in the assessment of the response to an antiangiogenic treatment in a rat brain tumor model. *Nucl Med Biol* (2011) **38**:781–93. doi:10.1016/j.nucmedbio.2011.01.010
- 22. Corroyer-Dulmont A, Pérès EA, Petit E, Durand L, Marteau L, Toutain J, et al. Noninvasive assessment of hypoxia with 3-[18F]-fluoro-1-(2-nitro-1-imidazolyl)-2-propanol ([18F]-FMISO): a PET study in two experimental models of human glioma. *Biol Chem* (2013) **394**:529–39. doi:10.1515/hsz-2012-0318
- 23. Swanson KR, Chakraborty G, Wang CH, Rockne R, Harpold HLP, Muzi M, et al. Complementary but distinct roles for MRI and 18F-fluoromisonidazole PET in the assessment of human glioblastomas. J Nucl Med (2009) 50:36–44. doi:10.2967/jnumed.108.055467
- Belloli S, Brioschi A, Politi LS, Ronchetti F, Calderoni S, Raccagni I, et al. Characterization of biological features of a rat F98 GBM model: a PET-MRI study with [18F]FAZA and [18F]FDG. *Nucl Med Biol* (2013) 40:831–40. doi:10. 1016/j.nucmedbio.2013.05.004
- 25. Beppu T, Terasaki K, Sasaki T, Fujiwara S, Matsuura H, Ogasawara K, et al. Standardized uptake value in high uptake area on positron emission tomography with 18F-FRP170 as a hypoxic cell tracer correlates with intratumoral oxygen pressure in glioblastoma. *Mol Imaging Biol* (2014) 16:127–35. doi:10. 1007/s11307-013-0670-7

- Fleming IN, Manavaki R, Blower PJ, West C, Williams KJ, Harris AL, et al. Imaging tumour hypoxia with positron emission tomography. *Br J Cancer* (2015) 112:238–50. doi:10.1038/bjc.2014.610
- 27. Koch CJ, Scheuermann JS, Divgi C, Judy KD, Kachur AV, Freifelder R, et al. Biodistribution and dosimetry of 18F-EF5 in cancer patients with preliminary comparison of 18F-EF5 uptake versus EF5 binding in human glioblastoma. *Eur J Nucl Med Mol Imaging* (2010) **37**:2048–59. doi:10.1007/s00259-010-1517-y
- Spence AM, Muzi M, Swanson KR, O'Sullivan F, Rockhill JK, Rajendran JG, et al. Regional hypoxia in glioblastoma multiforme quantified with [18F]fluoromisonidazole positron emission tomography before radiotherapy: correlation with time to progression and survival. *Clin Cancer Res* (2008) 14:2623–30. doi:10.1158/1078-0432.CCR-07-4995
- Toma-Dasu I, Uhrdin J, Antonovic L, Dasu A, Nuyts S, Dirix P, et al. Dose prescription and treatment planning based on FMISO-PET hypoxia. *Acta Oncol* (2012) 51:222–30. doi:10.3109/0284186X.2011.599815

 Titz B, Kozak KR, Jeraj R. Computational modelling of anti-angiogenic therapies based on multiparametric molecular imaging data. *Phys Med Biol* (2012) 57:6079–101. doi:10.1088/0031-9155/57/19/6079

Conflict of Interest Statement: The authors declare that the research was conducted in the absence of any commercial or financial relationships that could be construed as a potential conflict of interest.

Copyright © 2015 Corroyer-Dulmont, Chakhoyan, Collet, Durand, MacKenzie, Petit, Bernaudin, Touzani and Valable. This is an open-access article distributed under the terms of the Creative Commons Attribution License (CC BY). The use, distribution or reproduction in other forums is permitted, provided the original author(s) or licensor are credited and that the original publication in this journal is cited, in accordance with accepted academic practice. No use, distribution or reproduction is permitted which does not comply with these terms.